## **BRIEF ARTICLES**

# A Postherpetic Isotopic Response Presenting as a Granuloma Annulare-Like Inflammatory Reaction

Haley D. Heibel, MD<sup>1</sup>, Clay J. Cockerell, MD, MBA<sup>2,3</sup>

#### **ABSTRACT**

Isotopic response refers to the occurrence of a new, unrelated cutaneous disease occurring at the same location of a previous healed disease. The etiology of isotopic responses is still not completely understood. Theories have included that viral particles may lead to the development of the second disease, the destruction of nerve fibers by herpes zoster may lead to an indirect influence on the immune system, an alteration of microcirculation from inflammation that causes future insults to localize to the same site, and an exaggerated and atypical hypersensitivity reaction to tissue antigens, viral antigens, or immune complex deposition. A wide variety of disease processes have been reported as the second disease in an isotopic response.

Here, we discuss a case of an isotopic response following herpes zoster in which the second disease involved a granuloma annulare (GA)-like inflammatory reaction that resolved and recurred. These findings support the theory that the skin affected by herpes zoster is affected in a way that makes it a focus for the manifestation of further skin diseases.

### INTRODUCTION

"Wolf's isotopic response" refers to the occurrence of a new, unrelated cutaneous disease occurring at the same location of a previous healed disease. 1-3 It has been considered to be analogous to but distinct from Koebner phenomenon, the isomorphic response, which describes the appearance of the same disease at another location induced by injury. 1-3 Consequently. "isotopic" means "at the same place," and "isomorphic" means "the morphology".2 Here, an isotopic response is described in a patient who had herpes

zoster, who subsequently developed a granuloma annulare (GA)-like inflammatory reaction in the affected area of herpes zoster that resolved and then recurred.

#### **CASE PRESENTATION**

A 73-year-old male presented to the dermatologist one month after being diagnosed with herpes zoster by his primary care physician. When he presented, he complained of a pruritic rash on his right chest and back. Physical examination revealed zosteriform distribution of erythematous papules and plaques on his

September 2020 Volume 4 Issue 5

<sup>&</sup>lt;sup>1</sup>Department of Pediatrics, SUNY Downstate Health Sciences University, Brooklyn, NY, USA

<sup>&</sup>lt;sup>2</sup>Cockerell Dermatopathology, Dallas, TX, USA

<sup>&</sup>lt;sup>3</sup>Departments of Dermatology and Pathology, UT Southwestern Medical Center, Dallas, TX, USA

SKIN

right chest and back (Figure 1). In addition, he had a severe eruption of the right axilla consisting of erythema, erosion, oozing, and crusting.

Biopsy of the back showed a perivascular infiltrate of lymphocytes with histiocytes in the dermis between and among collagen bundles in a palisaded pattern with sparse collections of mucin, consistent with GA or a GA-like process (Figure 2). Cultures of the axilla revealed the persistence of varicella zoster virus, along with a mixed bacterial infection consisting of Escherichia coli, Enterococcus faecalis, and Pseudomonas aeruginosa. The eruption was treated with clobetasol cream resulting in clinical resolution within 2 weeks. The mixed infection of the axilla was treated with valacyclovir (1 gram twice daily for 7 days) and sensitivity-based treatment with linezolid (600 mg twice daily for 10 days) with clinical resolution within 2 weeks.

However, 5 weeks later, he developed erythematous papules and plaques in a zosteriform distribution in the previously affected area of his right trunk (Figure 3). Histopathological examination again revealed granulomatous dermatitis with lymphocytic infiltrate, suggestive of GA or a GA-like process. PAS and Fite stains were negative, and immunohistochemical staining for Treponema pallidum was negative. After 4 weeks of treatment with oral prednisone therapy (40 mg daily for 7 days, then 20 mg daily for 7 days) and clobetasol topical steroid therapy, the lesions had substantially resolved, with only faint erythema present at the previously involved sites.

#### **DISCUSSION**

In this isotopic response, herpes zoster was the first disease, and the second disease was a GA-like inflammatory reaction. This patient's presentation was complicated by the presence of an infection in the axilla involving multiple bacteria and active herpes What is interesting about this zoster. presentation resolution and is the of **GA-like** subsequent recurrence а inflammatory reaction in a zosteriform distribution in the setting of an isotopic response.

**Figure 1.** Granuloma annulare-like inflammatory reaction consisting of a zosteriform distribution of erythematous papules and plaques on the right back. This eruption extended to the right chest.

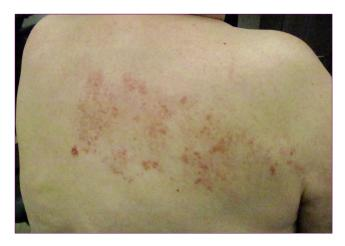

**Figure 2.** Histopathological findings consistent with granuloma annulare or a granuloma annulare-like process. There is a perivascular infiltrate of lymphocytes with histiocytes in the dermis between and among collagen bundles in a palisaded pattern with sparse collections of mucin.

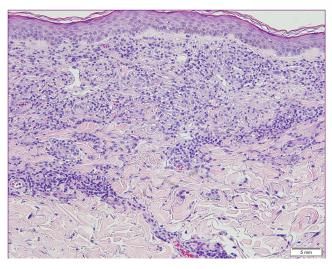

September 2020 Volume 4 Issue 5

**Figure 3.** Recurrence of a granuloma annulare-like inflammatory reaction consisting of a zosteriform distribution of erythematous papules and plaques on the right back. This eruption extended to the right chest.

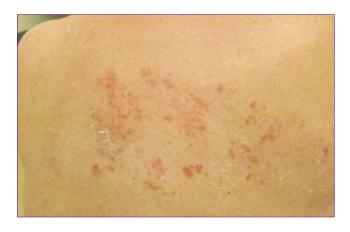

The first disease in an isotopic response is frequently herpes zoster.<sup>2</sup> Herpes simplex, varicella, and thrombophlebitis also have been reported as first diseases in this phenomenon, but are less common.2 Several types of cutaneous lesions and disease processes have occurred as the second disease in an isotopic response, including acneiform eruption, angiosarcoma, basal cell carcinoma, comedones, contact dermatitis. cutaneous metastasis internal carcinoma, furunculosis, granuloma granulomatous vasculitis. annulare. Kaposi's sarcoma, impetigo, leukemia, lichen planus, lymphoma, morphea. molluscum contagiosum, pseudolymphoma, squamous carcinoma. psoriasis. cell xanthomatous changes, tinea, tuberculoid granuloma, and others.<sup>2,4,5</sup>

Multiple theories have been proposed to describe the localization of the second disease in an isotopic response, including viral etiology (viral particles lead to the development of the second disease), immunologic etiology (atypical and exaggerated hypersensitivity reaction to tissue antigens, viral antigens, or immune complex deposition), neural etiology

(destruction of nerve fibers may have an indirect influence on the immune system), (alteration etiology and vascular microcirculation from inflammation may cause future insults to localize to the same site).<sup>2,6</sup> Evidence which supports the neural etiology include the expression of cell membrane receptors for neuropeptides, neurotransmitters. and hormones immune cells and that cytokines can influence the peripheral and central nervous systems.<sup>6</sup> As herpes zoster is the most common first disease in an isotopic response and can cause destruction of the A-delta and C fibers in the mid and lower dermis, it may be that the neurological alteration and subsequent interaction with immune system leads the to the development of the second disease.6 Additionally, the first disease may cause long-lasting immunologic changes, making an area of skin more susceptible to the development of а second disease.2 Therefore, Ruocco et al.<sup>6</sup> support the hypothesis that there is an interaction between the neurological and immune systems, in which neural alteration leads to subsequent impairment of immunologic function. Viral and vascular mechanisms may be cofactors in this process.

Zosteriform granulomatous reactions at the sites of previously healed herpes zoster lesions have been described.<sup>7-9</sup> Granulomatous inflammatory infiltrates may represent delayed hypersensitivity reactions to varicella zoster virus glycoproteins or altered tissue antigens.<sup>8,9</sup> Granulomatous reactions may occur due to nerve damage and persisting viral particles, which may lead to the secretion of interleukin-4 and other inflammatory cells.<sup>5</sup>

Multiple diseases occurring simultaneously in a postherpetic isotopic response have been reported.<sup>5,10</sup> Here, there was a GA-

September 2020 Volume 4 Issue 5

SKIN

like inflammatory reaction that localized to the site of previously affected herpes zoster at separate points in time. These findings support the theory that skin previously affected by herpes zoster is altered in a way that makes it a focus for the manifestation of further skin diseases. While the interaction of the neurological and immune systems may play a role in this process, it is unclear how the milieu of inflammatory cells, cvtokines. neuropeptides and mav contribute to the development of such a wide array of second disease processes that have been reported in isotopic responses.

Abbreviations: Granuloma annulare (GA)

**Acknowledgements:** The authors would like to thank Mark Heibel, MD, for providing the clinical case and clinical photographs and reviewing the manuscript. We would also like to thank Amor Khachemoune, MD, for reviewing this manuscript.

**Prior Presentations:** This case has previously been presented at the Department of Dermatology at the University of Wisconsin-Madison Didactics Session; September 18, 2018; Madison, Wisconsin, USA.

Conflict of Interest Disclosures: None

Funding: None

Corresponding Author: Haley D. Heibel, MD 2110 Research Row Suite 100

Dallas, TX 75235 Phone: 402-525-0134

Email: haleyheibel@gmail.com

#### References:

- Lora V, Cota C, Kanitakis J. Zosteriform lichen planus after herpes zoster: Report of a new case of wolf's isotopic phenomenon and literature review. *Dermatol Online J.* 2014;20(11).
- 2. Wolf R, Brenner S, Ruocco V, Filioli FG. Isotopic response. *Int J Dermatol*. 1995;34(5):341-348.
- 3. Wolf R, Wolf D, Ruocco V, Ruocco E. The role of skin trauma (isotopic and isomorphic) in the distribution of morphea. *J Am Acad Dermatol*. 2015;72(3):560-561.

- 4. Turel A, Ozturkcan S, Sahin MT, Turkdogan P. Wolf's isotopic response: A case of zosteriform lichen planus. *J Dermatol.* 2002;29(6):339-342.
- Wang T, Zhang M, Zhang Y, et al. Wolf's isotopic response after herpes zoster infection: A study of 24 new cases and literature review. *Acta Derm Venereol.* 2019;99(11):953-959.
- 6. Ruocco V, Ruocco E, Ghersetich I, Bianchi B, Lotti T. Isotopic response after herpesvirus infection: An update. *J Am Acad Dermatol*. 2002;46(1):90-94.
- Kapoor R, Piris A, Saavedra AP, Duncan LM, Nazarian RM. Wolf isotopic response manifesting as postherpetic granuloma annulare: A case series. Arch Pathol Lab Med. 2013;137(2):255-258.
- 8. Levy J, Barber D, Robertson L. Granuloma annulare as an isotopic response to herpes zoster. *J Cutan Med Surg.* 2014;18(6):413-419.
- Serfling U, Penneys NS, Zhu W, Sisto M, Leonardi C. Varicella-zoster virus DNA in granulomatous skin lesions following herpes zoster. *J Cutan Pathol*. 1993;20(1):28-33.
- Jenkins AM, Skinner D, North J. Postherpetic isotopic responses with 3 simultaneously occurring reactions following herpes zoster. *Cutis*. 2018;101(3):195-197.