### **BRIEF ARTICLE**

### Verrucous Cyst in a Seven-Year-Old Girl

Ehiaghe Lonia Anaba FWACP, FMCP, MSc<sup>1,2</sup>, Mumini Wemimo Rasheed FMCPath, MWACP<sup>3</sup>

#### **ABSTRACT**

Verrucous cyst is an uncommon manifestation of human papilloma virus infection. Diagnosis is histopathological and characterized by verrucous changes in an epidermal cyst. This is a report of verrucous cyst in a seven-year-old girl who had an asymptomatic nodule on her hand.

#### **INTRODUCTION**

Verrucous cysts (VC) are rare uncommonly documented. They are reported to be epidemoid cysts with viral cytopathic features in keeping with human papilloma virus (HPV) infection. 1,2 The term VC was coined by Meyer et al in 1991 and they referred to it as a new manifestation of HPV infection.<sup>2</sup> Since then, a search of PUBMED reveals ten more reports of VC.1,3-5 VC occurs irrespective of the immune status of the affected individual and it has no age nor gender predilection. 1,3,4,6 This is a case report of verrucous cyst in a seven-year old girl.

#### **CASE REPORT**

This is a report of a seven-year old girl who had a complaint of a nodule on the palmar surface of her left hand. The duration of the nodule was not stated in the clinical history. She had no medical history except for this nodule. A clinical diagnosis of foreign body granuloma was made and an excisional biopsy was ordered. The excised cyst

measured 1x1x0.5cm on gross examination at the laboratory. A diagnosis of verrucous cyst was made. The diagnosis was based on histopathological evaluation of the lesion with H&E staining which showed, massive hyperkeratosis, acanthosis overlying a middermal cyst. The cyst wall was orthokeratotic, papillomatous, acanthotic and composed of keratohyaline containing keratinocytes (**Figure 1**). The cyst contained a proliferation of nodular structures separated by hyaline membrane and each nodule characterized by squamous eddies with viral cytopathic effect (Figures 2 and 3).

#### **DISCUSSION**

Verrucous cyst (VC) is a benign relatively uncommon cyst with intracystic features typical of verruca vulgaris.<sup>1,4</sup> Although, VC occurs mostly in children, any age can be affected.<sup>1,4,5</sup> There is no gender predilection and it can occur on any anatomical site including the face.<sup>1,4,5,7</sup> Clinically, VC occurs as a solitary growth like in the index case.<sup>1</sup> It is a Human papilloma virus infection and the serotypes responsible for VC include: types

March 2024 Volume 8 Issue 2

<sup>&</sup>lt;sup>1</sup> Lagos State University College of Medicine/ClinaLancet Laboratory, Lagos

<sup>&</sup>lt;sup>2</sup> Lagos State University Teaching Hospital, Lagos, Nigeria

<sup>&</sup>lt;sup>3</sup> Federal University of Dutse, Jigawa State, Dutse, Nigeria

## **SKIN**

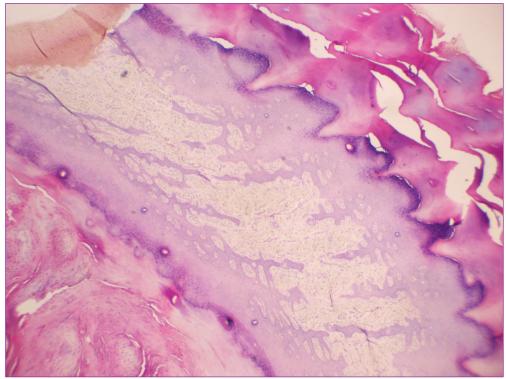

Figure 1. Hyperkeratotic, papillomatous cyst wall. H&E X 20

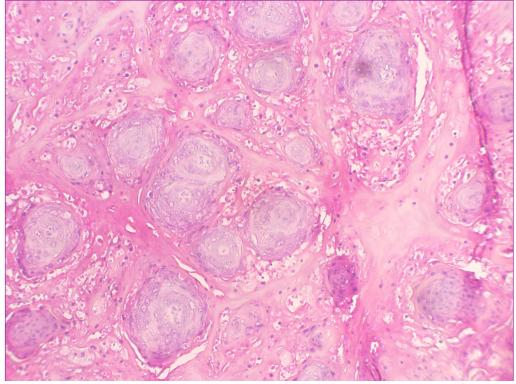

Figure 2. Intracystic nodules seperated by esinophilic stroma. H&E X 20

# SKIN

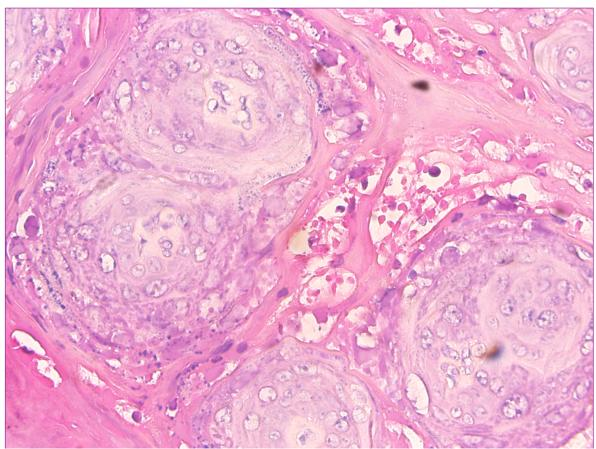

Figure 3. Intracystic nodules showing viral cytopathic effect (Koilocytes). H&E X 40

SKIN

1, 2, 3, 4, 10, 24, 27, 57, 60, 63 and 65.1,3,4,8 Incubation period is documented to be 3 weeks to 8 months. [3] Clinically, VC has been misdiagnosed as Kaposi sarcoma, epidemoid cyst, basal cell carcinoma and dermatofibroma. 6,9,10

Verrucous cyst is a histopathological diagnosis and the term VC was coined by Meyer et al.<sup>2</sup> Histopathologically, VC appears as a wart (verruca vulgaris) invaginated into an epidermoid cyst. 1,2,6,9 The cyst wall is lined by stratified squamous epithelium, papillomatosis, shows ortho and parakeratosis, hypergranulosis. Within the cyst, squamous eddies and viral cytopathic effect on the keratinocytes (koilocytes) is seen. 1,2,6,9,10 histopathological These features were reported in the nodule from the index patient. Verrucous change is proposed to be either superimposed on an infundibular cyst or it is the trigger for an infundibular cvst.9,11 addition. sebaceous and melanocytic differentiation have been VC.4 reported in These epidermal differentiations in addition to the common connection of VC to the epidermis and the formation of squamous eddies is attributed to the follicular origin of VC.4,11 Also, squamous cell carcinoma has been reported to arise from a VC and this is irrespective of the duration of the VC.5,12 Treatment of VC is usually by complete excision.

This case report is similar to that already documented in literature. Our patient is of the pediatric age, presented with a solitary asymptomatic growth. The histopathology of the excised cyst was typical of what had been documented in literature by Meyer *et al* who coined the phrase verrucous cyst. 2

This report is limited by the inability to perform immunohistochemistry and polymerase chain reaction (PCR) tests for confirmation and serotyping of the HPV for,

financial reasons and unavailability at the facility. This case report was written to draw attention to this rare manifestation of human papilloma virus infection.

Conflict of Interest Disclosures: None

Funding: None

#### **Corresponding Author:**

Ehiaghe L Anaba

Lagos State University College of Medicine Medicine/ Lagos State University Teaching Hospital, Lagos, Nigeria, 1-5 Oba Akinjobi Way, Ikeja, Lagos, Nigeria.

Phone: +2348030495911 Email: ehianaba@yahoo.com

#### References:

- Nanes BA, Laknezhad S, Chamseddin B, Doorbar J, Mir A, Hosler GA et al. Verrucous pilar cysts infected with beta human papillomavirus. J Cutan Pathol. 2020;47:381-386.
- 2. Meyer LM, Tyring SK, Little WP. Verrucous cyst. Arch Dermatol. 1991;127:1810-1812
- Doorbar J, Egawa N, Griffin H, Kranjec C, Murakami I. Human papillomavirus molecular biology and disease association. Rev Med Virol. 2015;25(s1):2-23
- Hardin J, Gardner JM, Colomé MI, Chévez-Barrios P. Verrucous cyst with melanocytic and sebaceous differentiation: a case report and review of the literature. Arch Pathol Lab Med. 2013;137:576-579.
- Chen CH, Yang CC, Lee YY, Ho YY. Squamous cell carcinoma arising in a verrucous cyst-like lesion: A case report. Dermatol Sin 2021;39:151-152
- Valiathan M, Rao L, Suvarna N. Verrucous Cyst in an Immunocompromised Patient. The Internet Journal of Pathology. 2008;9:1-4
- Khullar G, Chandra M, Bhargava A. Verrucous epidermoid cyst on the back containing high risk human papillomaviruses-16 and 59. Australas J Dermatol. 2021;62:e133-e134
- 8. Kim H, Seok JY, Kim SH, Cho NH, Chung WS, Hann SK *et al.* Human papillomavirus 59 identified in verrucous cyst of the flank. Eur J Dermatol. 2006;16:254–257.
- 9. Reis MD, Tellechea O, Baptista AP. Verrucous cyst. Eur J Dermatol. 1998;8:186-188.
- 10. Soyer HP, Schadendorf D, Cerroni L, Kerl H. Verrucous cysts: histopathologic characterization and molecular detection of human

March 2024 Volume 8 Issue 2



- papillomavirus-specific DNA. J Cutan Pathol. 1993;20:411-417.
- Fernandez-Flores A. Morphologic Image on Infundibular Origin of Verrucous Cyst. The American Journal of Dermatopathology. 2008;30:199-200
- 12. Kim JW, Kang CS, Lee JH, Chung KJ. Squamous cell carcinoma identified in a thickwalled epidermal cyst with a recurrent ulcer. Arch Plast Surg 2019;46:94-95.