BRIEF ARTICLE

Unique Periocular Presentation of Tinea Faciei in an Adolescent Female: Case Report and Discussion

Jessica Kim, OMS-IV, BS¹, Joseph M. Dyer, DO¹

¹ Philadelphia College of Osteopathic Medicine, Suwanee, GA

ABSTRACT

Dermatophytosis of the face, also known as tinea faciei, may have a variable clinical presentation. A presumed clinical diagnosis of dermatophytosis should be confirmed with microscopy, culture, and or real-time polymerase chain reaction (RT-PCR). Initially misdiagnosed after negative real-time polymerase chain reaction, we report a case of bilateral periocular tinea secondary to *Trichophyton mentagrophytes*, a dermatophyte often transmitted from guinea pigs and rabbits.

INTRODUCTION

Dermatophytes are fungi of the genera Microsporum. Trichophyton. Epidermophyton often superficially infecting hair, nails, and skin of their host. Depending on their reservoir, dermatophytes are classified into anthropophilic, geophilic, and zoophilic species, transmitting to humans from human, soil, or animal, respectively.2 Dermatophytes will invade the stratum corneum by releasing keratinase³, eliciting an inflammatory response. This results in the classic features of an ervthematous, annular patch or plaque circumscribed by scales with a central clearing, vesicles, and or pustules.4 Up to 70% of patients with tinea faciei may be misdiagnosed1, potentially due to prior inappropriate treatment masking characteristic features, eliciting so-called tinea incognito. Clinical diagnosis of tinea faciei, which accounts for 3 to 4% of dermatophytoses3, should be confirmed with microscopy, culture, and or real-time polymerase chain reaction (RT-PCR) due to its mimicry of other diagnoses. We report a case of bilateral periocular tinea, initially misdiagnosed and incorrectly treated, secondary to *Trichophyton mentagrophytes*, a dermatophyte often transmitted from guinea pigs and rabbits.⁵

CASE REPORT

14-vear-old airl presented to dermatology office for a third re-evaluation of a progressively worsening bilateral periocular rash of four months. Physical examination exhibited erythematous scaly plaques and pustules with moderate swelling around each eye (Figure 1 and 2). Lack of response to over-the-counter hydrocortisone cream. moisturizers. and fragrance-free. hypoallergenic soap prompted the patient to seek dermatologic counseling. She was initially diagnosed with seborrheic dermatitis and prescribed tacrolimus 0.1% ointment and then a trial of ruxolitinib 1.5% cream.

SKIN

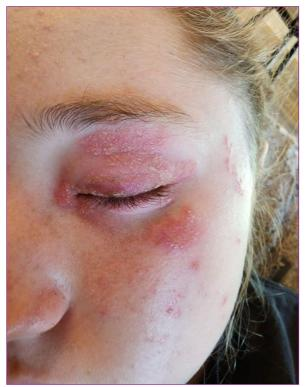

Figure 1. Erythematous, papulosquamous pustules and plaques surrounding the left periocular with associated eyelid swelling.

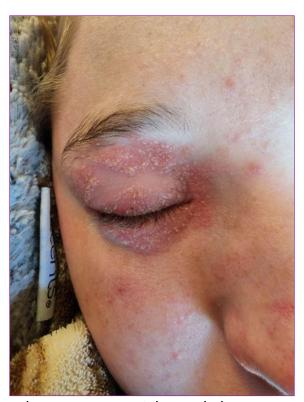

Figure 2. Erythematous, papulosquamous pustules and plaques surrounding the right periocular with associated eyelid swelling.

SKIN

After these topical prescriptions failed to improve her condition, she was diagnosed with periorificial dermatitis and prescribed oral doxycycline 50 mg and pimecrolimus 1% cream. A RT-PCR swab was obtained to ruleout bacterial or fungal causes, returning positive for Cutibacterium acnes. However, treatment failure prompted further investigation. Microscopy of a potassium hydroxide (KOH) preparation revealed branching hyphae with septation, diagnostic of dermatophytosis (Figure 3). A fungal culture was ordered for speciation, and the patient began ketoconazole 2% cream twice daily and terbinafine 250 mg daily for 30 days.

Four weeks later. fungal culture demonstrated arowth of Trichophyton mentagrophytes. Upon further questioning, the patient was noted to have three cats and rabbits. elucidating the potential inoculation source. After 1 month treatment, the patient was clear with no residual periocular erythema, scaly plagues, or pustules.

DISCUSSION

Trichophyton mentagrophytes dermatophyte frequently associated with herbivorous mammals. Children small commonly acquire zoophilic dermatophytoses due increased to interactions with household pets: adolescent patient commonly had close contact with her pet rabbits, explaining why she alone in her family was infected. Another unique presentation in our patient's case was the bilateral periocular distribution since superficial infectious processes are less likely present symmetrically. bilateral presentation statistically favors noninfectious, inflammatory dermatoses like

atopic dermatitis, psoriasis, contact dermatitis, or periorificial dermatitis.

A published case report in The Journal of Pediatrics details how a 6-year-old boy, presenting similarly to our patient with a periocular erythematous plague with scaling, was initially misdiagnosed with eyelid eczema.4 Only after several therapeutic failures was the correct diagnosis of tinea faciei determined. In a retrospective review between 2003 to 2009 from St. Louis Children's Hospital, ten cases of periocular tinea were identified, all following a similar course of initial misdiagnosis and incorrect treatment.6 In all ten cases at St. Louis Children's Hospital, the patients experienced loss of eyelashes. However, our patient retained her eyelashes emphasizing the difficulty in determining a common trend to aid in diagnosis.

Interestingly, the initial RT-PCR swab, sensitive for bacterial and fungal agents, returned positive for only C.acnes. In a published article reviewing the sensitivity and specificity of RT-PCR in the detection of dermatophyte infection, trials 1 to 3 showed a consistently high percentage of detection. Trial 1 with 22 established dermatophyte samples resulted in 100% sensitivity and specificity with the RT-PCR. Trial 2 with 105 established dermatophyte samples resulted in an overall 90% sensitivity. Trial 3 with 195 samples compared RT-PCR to the gold standard of microscopy and culture, RT-PCR had a 100% sensitivity and an additional 21% dermatophyte detection compared to the gold standard. Despite these statistics, our patient's initial RT-PCR returned negative for fungal organisms.7 It is unclear whether the negative result was due to insufficient sampling or infection duration as the fungal culture, six weeks later, returned positive for Trichophyton mentagrophytes. However, that

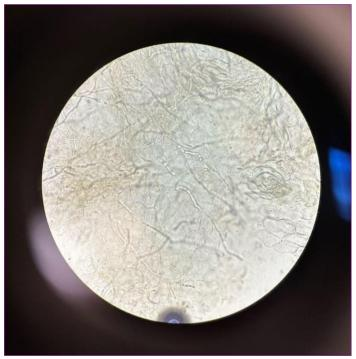

Figure 3. Microscopy of a KOH preparation reveals branched, septated filamentous hyphae crossing over keratinocytes, diagnostic features of dermatophytosis.

initial negative result contributed to weeks of delay in appropriate treatment.

CONCLUSION

With papulosquamous any eruption, considering tinea is imperative due to its ability to imitate other conditions. Though RT-PCR has an almost two times greater sensitivity and specificity than the gold standard of microscopy and culture, our initial swab returned negative.7 A negative result should not exclude tinea as a differential diagnosis nor dissuade the diagnostician from obtaining a microscopic prep and culture. Only upon reassessment with a potassium hydroxide preparation was the correct diagnosis for our patient determined. Maintaining a level of clinical suspicion despite negative diagnostic results may hasten correct diagnosis unusual presentations of tinea faciei.

Conflict of Interest Disclosures: None

Funding: None

Corresponding Author:

Jessica Kim, OMS-IV, BS

Philadelphia College of Osteopathic Medicine,

Suwanee, GA

Phone: 404-414-4670 Email: <u>ik0493@pcom.edu</u>

References:

- Refs Chang HJ. Periocular rash. *JAMA*. 2011;306(11):1263-1264. doi:10.1001/jama.2011.1290
- 2. Hainer BL. Dermatophyte infections. *Am Fam Physician*. 2003;67(1):101-108.
- 3. Lin RL, Szepietowski JC, Schwartz RA. Tinea faciei, an often deceptive facial eruption. *Int J Dermatol.* 2004;43(6):437-440. doi:10.1111/j.1365-4632.2004.02339.x
- 4. Amigo M, Milani-Nejad N, Mosser-Goldfarb J. Periocular Tinea faciei. *The Journal of Pediatrics*. 2020;221:255-256. doi:10.1016/j.jpeds.2020.02.031
- 5. Czaika VA, Lam PA. Trichophyton mentagrophytes cause underestimated contagious zoophilic fungal infection.



- *Mycoses.* 2013;56 Suppl 1:33-37. doi:10.1111/myc.12069
- 6. Basak SA, Berk DR, Lueder GT, Bayliss SJ. Common features of periocular tinea. *Arch Ophthalmol.* 2011;129(3):306-309. doi:10.1001/archophthalmol.2011.14
- 7. Lin BB, Pattle N, Kelley P, Jaksic AS. Multiplex RT-PCR provides improved diagnosis of skin and nail dermatophyte infections compared to microscopy and culture: a laboratory study and review of the literature. *Diagn Microbiol Infect Dis*. 2021;101(3):115413. doi:10.1016/j.diagmicrobio.2021.115413